

Intra articular injection of collagen versus hyaluronic acid for treatment of pain and joint noise in anterior disc displacement of the temporomandibular joint.

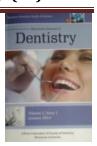

Sakr M. I¹, EA Yousef¹; Wael M. S¹

1Teaching assistant, faculty of oral and dental medicine, Delta university for science and technology, Egypt. 2Lecturer of oral and maxillofacial surgery, Faculty of Dentistry, Mansoura University, Egypt. 3Assistant professor of oral and maxillofacial surgery, Faculty of Dentistry, Mansoura University, Egypt.

Abstract:

Background: Anterior disc displacement with reduction (ADDWR) is one of the most common temporomandibular disorders (TMDs). Many medications have been used for intra-articular injection in TMJ for treatment of ADDWR. One of the widely used medications is Hyaluronic acid (HA) due to its biological functions inside body joints. Collagen also has a very crucial role for keeping integrity of joints which has never been intra-articularly injected for treatment of any TMD.

Aim of the study: The aim of this study is to compare the intra-articular injection of collagen versus HA as a treatment of Anterior disc displacement of TMJ.

Methodology: 29 patients (30 joints) seeking treatment of ADDWR were randomly divided into two groups, group I patients were injected with collagen, while group II were injected with HA. The two groups were evaluated at 1 week, 1 month and 3 months post-operatively to the second injection according to Modified Helkimo's index for TMDs and according to lateral range of motion (lateral movement).

Results: No significant difference was found between the two groups in any of the evaluation variables.

Conclusion: the result confirms the crucial roles of HA as beneficial medication for treatment of ID and other TMDs. Also, it gives the chance for further investigations of collagen as a treatment of TMDs.

Keywords: Internal Derangement, Collagen, Hyaluronic acid, Intra-articular injection

Introduction

MDs are generally classified into extra- and intraarticular types. Intra-articular disorders include internal derangement, osteoarthritis and inflammatory arthritis and muscular, vascular, and neurologic diseases of extra-articular origin. The TMJ's internal derangement (ID) means that there is an altered condyle-disc-fossa relationship that interfere with the joint's smooth function. It accounts for 25% of TMJ disorders.

Various interventions have been proposed for management of A.D.D.W.R. Nonsurgical, including physical therapy, drug therapy, splint therapy, arthrocentesis, intra-articular injection etc., and invasive surgical intervention which includes disc repair and repositioning, discectomy condylotomy, arthroscopy, etc.Many agents have been proposed as an intra-articular injection material for treatment of anterior disc displacement with reduction including corticosteroids, hyaluronic acid (HA), nonsteroidal anti-inflammatory drugs (NSAIDs), dextrose, blood concentrates like platelet rich fibrin(PRF) and platelet rich plasma(PRP), ozone gas and even botulinum toxin type A (Botox).

Hyaluronic acid (HA) is considered one of the most effective agents that's commonly used in intra-articular injection for treatment of ID signs and symptoms. Its action comes from its several biological functions in joint space such as lubrication, scavenging free radicals, regulating cellular activity and filling joint spaces. In addition to its unusual rheological properties which enable HA to be injected through small pore needle

Collagen represents the quarter of mammalian protein mass. It plays a very crucial role in dealing with the loads

on the joint's structures (discs, muscles, tendons and ligaments). This is due to Anisotropy which is considered one of the most prominent properties of collagen. Lately in various studies ⁽⁹⁾, it has been intra-articularly injected in knees and couple of small joints for treatment of clinical signs and symptoms of osteoarthritis and myofascial pain. However, up to our knowledge, there is no previous study evaluated the effect of collagen intra-articular injection on any temporomandibular disorder.

Methodology:

29 patients (30 joints; 28 females and 1 male) seeking treatment of symptoms of anterior disk displacement were selected from the Outpatient Clinic of Oral and Maxillofacial Surgery department, Faculty of Dentistry, Mansoura University. They were diagnosed with ADDWR through clinical signs and symptoms. The age ranged from 18-50 years with mean age 31 years.

The patients were randomly divided into 2 groups; group I patients were injected with collagen (Guna collagen MD-small joints)*through 2 injections over 2 weeks (1ml / week). Group II patients were injected with HA (Gengigel syringe)**through 2 injections over 2 weeks (0.5 ml / week). The clinical manifestations were recorded according to Modified Helkimo's index for TMDs regarding Pain with movement(P), joint noise (S). Each variable has a

^{*(}Guna collagen MD-small joints)®: GUNA S.P.A, Via Palmanova 71, 20132 Milano, Italy.

^{**}Gengigel® 0.8% PROF.: Ricefarma, Milano, Italy.

score from 0-5 according to the severity of the manifestations.Before the procedure, every patient was informed about the procedures, the aim of the study, and the possible complications. A signed informed consentwas obtained from each of patients.

After scrubbing the skin overlying the TMJ with 10% Povidone-iodine solution and plugging the external auditory meatus with a cotton pledge, auriculotemporal nerve was anesthetized. The superior joint space was localized 10 mm anterior to the tragus and 2 mm below the canthal tragus line (Fig.1). For group I, 1 ml of collagen preparation was drawn from a ready-made vial (Guna collagen MD-small joints)in a plastic disposable 3 cc 29g syringe. For group II, 0.5 ml of HA (Gengigel syringe) comes in a readymade syringe, so a 29 g needle was mounted to the syringe hub. The needle then is slowly inserted to the point of injection into the SJS and the amount of the medication is slowly injected (Fig. 1). After that, the needle was slowly withdrawn and the patient was asked to gently manipulate his mandible in protrusive, vertical and lateral excursions to free up the disc.

The patients were given Instructions for soft diet and home physical therapy (moist heat and mandibular exercises 4 times daily for 1 month) and Antibiotic: Amoxicillin + clavulanic acid* 625 mg tablet three times daily for prophylaxis of any joint space infection (three times a day) for 5 days. Ibuprofen** 600mg tablets also was prescribed three times daily as an anti-inflammatory as it needed.

Patients were evaluated at 1 week, 1 month and 3 months from the time of the second injection, for improvement of signs and symptoms according to modified Helkimo's index for evaluation of temporomandibular dysfunction (13) regarding Pain (P), joint noise (S). at 1 week, 1 month and 3 months from the time of the second injection. Finally, the collected data were analyzed to compare between the two groups.

Results:

Regarding pain (P) in group I, there was a significant improvement among all intervals (P = 0.00)when preoperative pain was compared to that of 1 week (P = 0.001), 1 month (P = 0.005) and three months after the second injection. In group II, there was a significant difference between all intervals in group II (P=0.00)when preoperative pain was compared pain at 1 week (P = 0.001),1 month (P= 0.001) and three months (P= 0.001) from the second injection. Also, there is a significant difference in the improvement of pain at 1 month compared to 1 week (P= 0.014) and 3 months compared to 1 week (P= 0.02). When group I and group II were compared for improvement of pain there was no significant difference (P > 0.05) in the degree of pain at any of three post-operative follow up intervals 1 week (P= 0.88), 1 month (P= 0.21) and 3 months (P = 0.06).

Regarding joint noise in group I,there was a significant difference among all the intervals (P=0.00) when pre-operative noise compared to that after 1 week (P=0.00), 1 month (P=0.00), and three months (P=0.00), from the second injection. In group II, there was a significant difference among all the intervals (P=0.00) when pre-operative noise was compared to that after 1 week (P=0.00), 1 month $(P\ value=0.00)$ and 3 months (P=0.00) from the second injection. When the 2 groups were compared to each other no significant difference was found at 1 week $(P\ value=0.30)$, 1 month $(P\ value=0.33)$ and three months $(P\ value=0.33)$.

Discussion:

Several medications have been injected intraarticularly for treatment of several TMDs such as HA, corticosteroids, NSAIDs, IPRF, PRP and dextrose. This study compared the intra articular injection of collagen versus that of HA for treatment of anterior disc displacement with reduction. Up to our knowledge, this is the first study to include intra articular injection of collagen for treatment of any of TMDs. The previous studies that used collagen were in other joints such as knees, ankles and wrists.

Regarding pain (P) at Group I, patients showed a significant improvement which may coincides with may coincide with Friedrichs J et. al⁽¹⁴⁾, Del Nogal et al.⁽¹⁵⁾, and Hynes⁽¹⁶⁾ who described the anisotropy of collagen fibers and its crucial role in force distribution and transmission to the fibroblasts which forms collagen itself and help in tissue repair. This study also come in accordance with V. Reshkova et al.⁽¹⁰⁾ who reported significant improvement in joint movements without pain after intraarticular injection of collagen in patients with knee osteoarthritis. Milani L. et al.^(11, 12) also mentioned that promising results were recorded after intra-articular injection of collagen in 10 clinical trials including small joints.

For group (II), the reduction of pain (P), coincides with what was mentioned by Alpaslan and Alpaslan⁽¹⁷⁾; Kopp et al.⁽¹⁸⁾and Bjørnland et al.⁽¹⁹⁾ who compared intra-articular injection of HA versus that of corticosteroids and reported superior results in HA groups. The results also coincide with Tamer TM⁽⁷⁾ and Yamaguchi et al. (20) who mentioned that HA act as a free radical's scavenger which in turn reduces the hyperalgesia and joint pain produced from these radicals. On the other hand, another studies conducted by Kopp et al.(21) showed no significant difference between HA and corticosteroid groups who showed no improvement in signs and symptoms of other TMDs which is in contrary to the results of the current study. The disagreement may be attributed to the difference in the severity of signs and symptoms of osteoarthritis and internal derangement.

Considering joint noise (S) in group I, the results are parallel to the theory of Stegenga BJG^(26, 27), Dijkgraaf LC et al.⁽²⁸⁾who hypothesized that disc displacement can be a result of overloading the articular surfaces beyond their limits and damage and fibrillation of collagen fibers that results in increasing friction and adhesion ending by loss of

^{*}Augmentin 625 mg ®:GlaxoSmithKline Malta Limited, Registered in Malta No C38750. Registered Office: 1, First Floor, De La Cruz Avenue Qormi, QRM2458, Malta.

^{**}BRUFEN® 600 mg tablets: Abbott Egypt, Cairo, Egypt

co-ordination of the condylar disc complex during mandibular movements and joint noise. Also, the hydro-dissection caused by the injection may explain the reduction of joint noise in group I patients. (29, 30)

In group II, **reduction of joint noise** (S) can be attributed to the role of HA in lubrication keeping smooth co-ordinate movement subsequently absence of joint noise which coincides with the studies of Nitzan $D^{(31,\ 32)}$, Zardeneta et al.⁽³³⁾, and Tomida et al.⁽³⁴⁾.

Group II results also coincides with Schumacher et al. (35) and who reported that HA is responsible for holding and trapping Proteoglycan 4 (PRG4) AKA (lubricin) between the articular surface providing an important lubrication mechanism and less friction and stickiness which leads to joint noise.

The limitations of the current study are Small sample size in both groups, lack of knowledge of the appropriate

dose and number of collagen injection due to absence of any previous use of collagen in for treatment of any temporomandibular disorder, difficulty of obtaining the collagen vials and relative high cost of both HA and collagen.

Conclusion:

Despite the limitation of our study especially the lack of previous studies on intra-articular collagen injection in TMJ, the results of our studies open the door for further investigations on intra-articular injection of collagen in TMJ and if it can be used with other types of ID or any TMD. On the other hand, the results confirm HA as a beneficial material to be used for treatment of signs and symptoms of TMDs.

Table 7: Mann-Whitney Test and its statistical significance in comparing pain (P)in different intervals for group I and group II based on Modified Helkimo's Index for temporomandibular dysfunction:

Mean Rank			
Group I	Group II	_ Z value	P value
14.50	14.50	0.00	1.00
14.29	14.71	-0.15	0.88
16.21	12.79	-1.27	0.21
.=	1.1 = 0	100	
17.21	11.79	-1.89	0.06
	Group I 14.50 14.29	Group I Group II 14.50 14.50 14.29 14.71 16.21 12.79	Z Value

Table 17:Mann-Whitney Test and its statistical significance in comparing Signs of TMJ noise and disc derangement (S) in different intervals for group I and group II, based on Modified Helkimo's Index for temporomandibular dysfunction:

Intervals	Mean Rank		Z Value	P value
	Group I	Group II		
Pre-operative	13.79	15.21	-0.52	0.61
1 week	15.93	13.07	-1.04	0.30
1 month	15.71	13.29	-0.98	0.33
3 months	15.71	13.29	-0.98	0.33

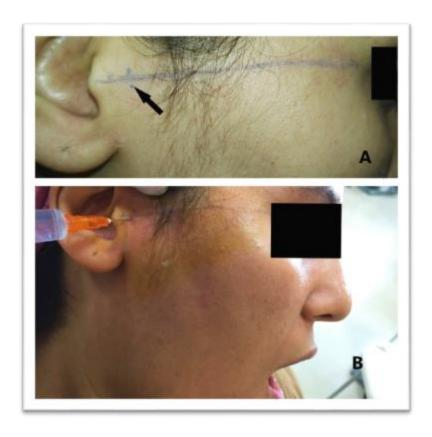

(Fig.1): a clinical intra-operative photograph showing A: localization of the anatomical land mark and the needle insertion point (black arrow); B: a clinical intra-operative photograph showing the injection of collagen in one of group I patients.

References

1.Hall MB, Brown RW, Baughman RAJOs, oral medicine, oral pathology. Histologic appearance of the bilaminar zone in internal derangement of the temporomandibular joint. 1984;58(4):375-81.

2.Daif ET. Role of intra-articular ozone gas injection in the management of internal derangement of the temporomandibular joint. Oral surgery, oral medicine, oral pathology, oral radiology 2012;113(6):e10-e4.

3. Slater JJH, de Leeuw RJCOMACAtCP. Internal Derangements of the Temporomandibular Joint. 2019:1881-918.

4. Gencer ZK, Özkiriş M, Okur A, Korkmaz M, Saydam L. A comparative study on the impact of intra-articular injections of hyaluronic acid, tenoxicam and betametazon on the relief of temporomandibular joint disorder complaints. Journal of Cranio-Maxillofacial Surgery. 2014;42(7):1117-21.

5.Fernández-Ferro M, Fernández-Sanromán J, Blanco-Carrión A, Costas-López A, López-Betancourt A, Arenaz-Bua J, et al. Comparison of intra-articular injection of plasma rich in growth factors versus hyaluronic acid following arthroscopy in the treatment of temporomandibular dysfunction: A randomised

prospective study. Journal of Cranio-Maxillofacial Surgery. 2017;45(4):449-54.

6.Bahgat MM, El-Helw NR, Abdelhamid AM, Emam MH. BOTULINUM TOXIN TYPE-A... AN EVOLVING TREATMENT MODALITY IN THE MANAGEMENT OF TEMPOROMANDIBULAR JOINT DISC DISPLACEMENT. Alexandria Dental Journal. 2018;43(2):57-61.

7.Tamer TM. Hyaluronan and synovial joint: function, distribution and healing. 2013;6(3):111.

8. Goiato MC, Da Silva E, de Medeiros R, Túrcio K, Dos Santos D. Are intra-articular injections of hyaluronic acid effective for the treatment of temporomandibular disorders? A systematic review. International journal of oral maxillofacial surgery 2016;45(12):1531-7.

9.Alfieri N. MD-Muscle in the management of myofascial pain syndrome. Journal Physiological Regulating Medicine. 2016;17:23-4.

10.Reshkova V, Rashkov R, Nestorova R. EFFICACY AND SAFETY EVALUATION OF GUNA COLLAGEN MDS INJECTIONS IN KNEE OSTEOARTHRITIS—A CASE SERIES OF 30 PATIENTS. PHYSIOLOGICAL REGULATING MEDICINE Journal. 2016.

- 11.Milani L. THE COLLAGEN MEDICAL DEVICES IN THE LOCAL TREATMENT OF THE ALGIC ARTHRO-RHEUMOPATHIES – REVIEW OF THE CLINICAL STUDIES AND CLINICAL ASSESSMENTS 2010-2012. PHYSIOLOGICAL REGULATING MEDICINE Journal. 2013:21-36.
- 12.Milani LJBpoc, Medicine icuPR. A new and refined injectable treatment for musculoskeletal disorders. 2010;1:3-15.
- 13.Kurita H, Kurashina K, Kotani A. Clinical effect of full coverage occlusal splint therapy for specific temporomandibular disorder conditions and symptoms. The Journal of Prosthetic Dentistry. 1997;78(5):506-10.
- 14. Friedrichs J, Taubenberger A, Franz CM, Muller DJ. Cellular Remodelling of Individual Collagen Fibrils Visualized by Timelapse AFM. Journal of Molecular Biology. 2007;372(3):594-607.
- 15.Del Nogal M, Luengo A, Olmos G, Lasa M, Rodriguez—Puyol D, Rodriguez—Puyol M, et al. Balance between apoptosis or survival induced by changes in extracellular-matrix composition in human mesangial cells: a key role for ILK-NFkB pathway. J Apoptosis. 2012;17(12):1261-74.
- 16. Hynes ROJc. Integrins: bidirectional, allosteric signaling machines. cell. 2002;110(6):673-87.
- 17.Alpaslan GH, Alpaslan C. Efficacy of temporomandibular joint arthrocentesis with and without injection of sodium hyaluronate in treatment of internal derangements. Journal of Oral and Maxillofacial Surgery. 2001;59(6):613-8.
- 18.Kopp S, Carlsson GE, Haraldson T, Wenneberg B. Long-term effect of intra-articular injections of sodium hyaluronate and corticosteriod on temporomandibular joint arthritis. Journal of Oral and Maxillofacial Surgery. 1987;45(11):929-35.
- 19.BJØRNLAND T, GJÆRUM AA, MØYSTAD A. Osteoarthritis of the temporomandibular joint: an evaluation of the effects and complications of corticosteroid injection compared with injection with sodium hyaluronate. Journal of Oral Rehabilitation. 2007;34(8):583-9.
- 20. Yamaguchi A, Tojyo I, Yoshida H, Fujita S. Role of hypoxia and interleukin-1β in gene expressions of matrix metalloproteinases in temporomandibular joint disc cells. Archives of Oral Biology. 2005;50(1):81-7.
- 21.Kopp S, Wenneberg B, Haraldson T, Carlsson GE. The short-term effect of intra-articular injections of sodium hyaluronate and corticosteroid on temporomandibular joint pain and dysfunction. Journal of Oral and Maxillofacial Surgery. 1985;43(6):429-35.
- 22.Ayesh EE, Jensen TS, Svensson P. Effects of intra-articular ketamine on pain and somatosensory function in temporomandibular joint arthralgia patients. Pain. 2008;137(2):286-94.
- 23. Tanaka E, Detamore MS, Mercuri LG. Degenerative Disorders of the Temporomandibular Joint: Etiology, Diagnosis, and Treatment. Journal of Dental Research. 2008;87(4):296-307.
- 24.Manfredini D, Piccotti F, Guarda-Nardini LJC. Hyaluronic acid in the treatment of TMJ disorders: a systematic review of the literature. 2010;28(3):166-76.

- 25. Guarda-Nardini L, Stifano M, Brombin C, Salmaso L, Manfredini DJOS, Oral Medicine, Oral Pathology, Oral Radiology, Endodontology. A one-year case series of arthrocentesis with hyaluronic acid injections for temporomandibular joint osteoarthritis. 2007;103(6):e14-e22.
- 26.Stegenga B, de Bont LG, Boering G, Nickerson Jr JWJC. Classification of temporomandibular joint osteoarthrosis and internal derangement. Part II: specific diagnostic criteria. 1992;10(2):107-17.
- 27.Stegenga BJG, Holland: University of Groningen. Temporomandibular joint osteoarthrosis and internal derangement. Diagnostic and therapeutic outcome assessment. 1991:12-21.
- 28.Dijkgraaf LC, de Bont LG, Boering G, Liem RSJJoO, Surgery M. The structure, biochemistry, and metabolism of osteoarthritic cartilage: a review of the literature. Journal of Oral and Maxillofacial Surgery 1995;53(10):1182-92.
- 29.MANFREDINI D, RANCITELLI D, FERRONATO G, GUARDA-NARDINI L. Arthrocentesis with or without additional drugs in temporomandibular joint inflammatory-degenerative disease: comparison of six treatment protocols*. 2012;39(4):245-51.
- 30.Rajapakse S, Ahmed N, Sidebottom AJ. Current thinking about the management of dysfunction of the temporomandibular joint: a review. British Journal of Oral and Maxillofacial Surgery. 2017;55(4):351-6.
- 31.Nitzan D, Nitzan U, Dan P, Yedgar S. The role of hyaluronic acid in protecting surface-active phospholipids from lysis by exogenous phospholipase A2. Rheumatology. 2001;40(3):336-40.
- 32.Nitzan DW. 'Friction and Adhesive Forces' Possible Underlying Causes for Temporomandibular Joint Internal Derangement. Cells Tissues Organs. 2003;174(1-2):6-16.
- 33.Zardeneta G, Milam SB, Schmitz JP. Iron-dependent generation of free radicals: Plausible mechanisms in the progressive deterioration of the temporomandibular joint. Journal of Oral and Maxillofacial Surgery. 2000;58(3):302-8.
- 34.Tomida M, Ishimaru JI, Murayama K, Kajimoto T, Kurachi M, Era S, et al. Intra-articular oxidative state correlated with the pathogenesis of disorders of the temporomandibular joint. British Journal of Oral and Maxillofacial Surgery. 2004;42(5):405-9.
- 35. Schumacher BL, Block JA, Schmid TM, Aydelotte MB, Kuettner KE. A Novel Proteoglycan Synthesized and Secreted by Chondrocytes of the Superficial Zone of Articular Cartilage. Archives of Biochemistry and Biophysics. 1994;311(1):144-52.